

Chronic Burn Wound w/ Venous Insufficiency

– George Ellis, MD

Chronic Wound after 2 Years of Ineffective Treatment
Concrete Chemical Burn



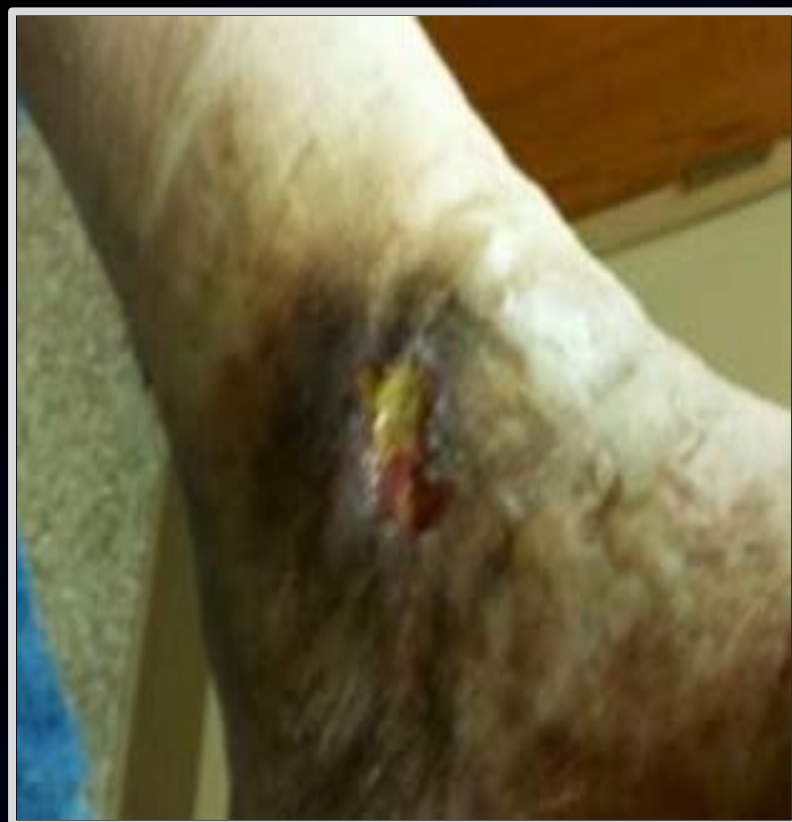

Day 1 Pre OxyBand



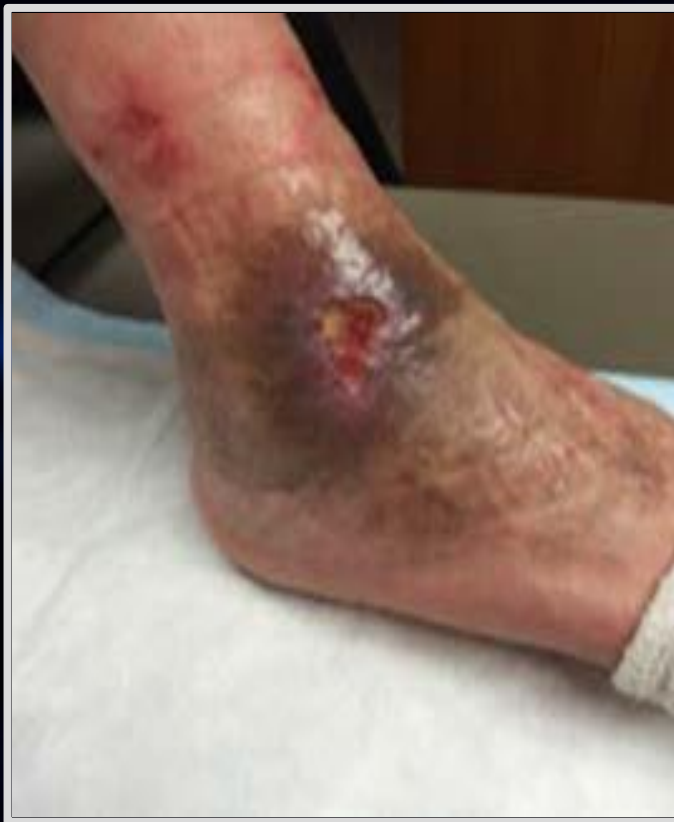

OxyBand- 30 Day



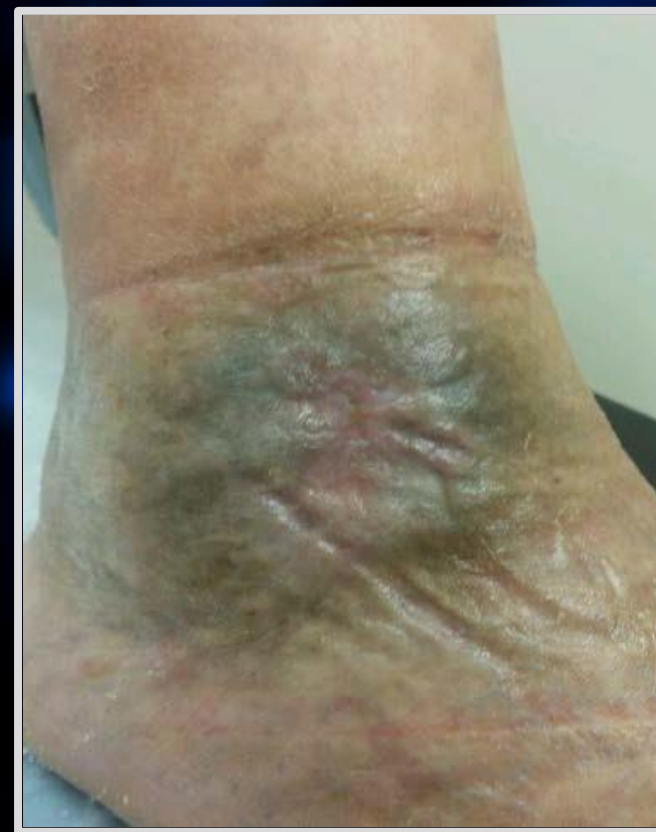

OxyBand- 90 Day